KOMMIDI SHANKARREDDY 20/09/2024 10:48:43

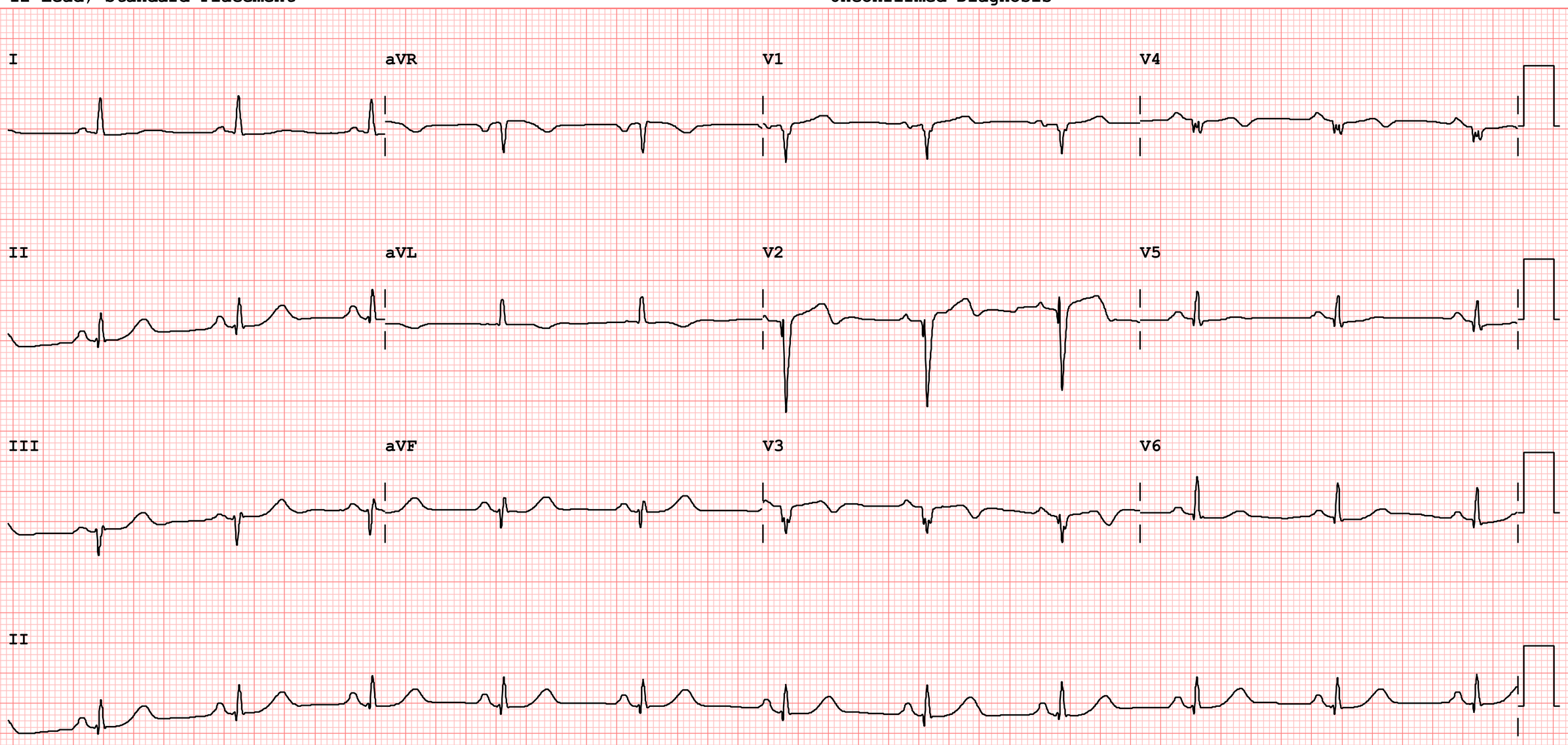
65 Years Male SRINIVASA HEART CENTRE,HNK,WGL.

Rate	66
RR	909
PR	143
QRSD	95
QT	433
QTcB	454
QTcF	447
--AXIS--	
P	62
QRS	14
T	81

. SINUS RHYTHM.....normal P axis, V-rate 50- 99
. ANTEROLATERAL INFARCT, AGE INDETERMINATE.....Q >35mS, flat/neg T, V3-V6,I,aVL

- ABNORMAL ECG -

12 Lead; Standard Placement Unconfirmed Diagnosis



Device: Speed: 25 mm/sec Limb: 10 mm/mV Chest: 10.0 mm/mV F 60~ 0.15-150 Hz 100B CL P?